



SCIENTIFIC LETTERS

Bilateral pseudoangiomatous stromal hyperplasia of the breast[☆]



Hiperplasia estromal pseudoangiomatosa mamaria bilateral

Dear Editor:

Pseudoangiomatous stromal hyperplasia of the breast (PASH) is a benign lesion of the mammary stroma that is relatively common in women of child-bearing age. Its presentation is variable, ranging from an incidental microscopic finding to the quick and massive enlargement of one or both breasts.¹

We present the case of a girl aged 10 years and 7 months with bilateral breast enlargement that started 5 months prior that was painful, accompanied by cutaneous eczema and cracks, without nipple inversion or secretions and without mammary lymphadenopathy. The patient experienced thelarche at age 9 years and 8 months, and menarche at 10 years and 6 months. There was no history of breast disease in the family. Her height was 147.4 cm (+1.19 SD), her weight 59.3 kg (+3.7 SD), and she had features corresponding to Tanner stage V. Each breast weighed approximately 2.5 kg, the distance from the suprasternal notch to the right nipple was 43.5 cm, and the distance from the notch to the left nipple was 41 cm (Fig. 1A). The complete blood count, chemistry panel and hormone panel (thyroid function tests, oestrogen, progesterone and prolactin levels) were normal. An ultrasound examination of the breast revealed breast tissue of normal appearance housing multiple solid oval shapes with well-defined borders and homogeneous echogenicity, suggestive of fibroadenomas in both breasts, the biggest of which was in the left breast (33.6 × 60 mm). A magnetic resonance imaging (MRI) scan of the breasts revealed multiple hypointense nodules in T1 images that were hyperintense in T2 images, occupying nearly the entire volume of the breast. Two biopsy samples of tissue were obtained that measured 2 × 2 × 1.2 cm. Their cytological examination revealed marked sclerosis of the breast parenchyma, with isolated ducts and lobules lined by a mildly hyperplastic epithelium. The mammary stroma featured a pattern of interconnected slit-like spaces lined with spindle cells

lacking atypia and mitotic figures (Fig. 2A). Immunohistochemical staining showed that the cells were negative for endothelial and lymphatic markers (CD31, WT1, D240), with a diffuse pattern of cells positive for CD34, BCL2 and SMA (Fig. 2B–D). These findings led to the diagnosis of PASH. The patient underwent surgery, with full resection of the lesion, removing masses that weighed 4200 g (right breast) and 3200 g (left breast), with maximum diameters of 35 × 25 × 10 cm and 25 × 20 × 10 cm, respectively. On gross examination, the resected tissue exhibited a fascicular architecture and multinodular hyperplasia (Fig. 1B). The histological examination revealed the same features as the cytological examination, confirming the diagnosis.

Pseudoangiomatous stromal hyperplasia of the breast was first described by Vuitch et al.² It is a histological diagnosis and is characterised by the presence of a network of channels or slit-like spaces lined by spindle or ovoid cells without atypia resembling endothelial cells on a hypocellular and markedly hyalinised stroma.¹ On immunohistochemical staining, the cells lining these vessel-resembling slits are negative for CD31, factor VIII, cyokeratin and S100 (positive in endothelial cells), and positive for CD34, SMA and BCL2 (myofibroblast markers).³ In some cases, the tissue tests positive for oestrogen and progesterone receptors, which supports the currently dominant pathophysiological hypothesis: myofibroblasts proliferate due to an abnormal response to these hormones, which would explain the presence of this disease in premenopausal women, women that use oral contraceptives or postmenopausal women under hormone replacement therapy.⁴

This is a benign lesion, in most cases an incidental finding in the evaluation of a different breast problem. It may also present as a solitary palpable mass, with well-defined borders, similar to a fibroadenoma,⁴ as multiple nodules, or as a large diffuse mass. Approximately 14% of cases present with irregular borders and excessively rapid growth, which requires ruling out a malignancy. Talu et al.⁵ found areas of PASH in 37 of 412 biopsy breast tissue samples, associated with fibrosis in 46% of cases.

An ultrasound examination of the breast is the imaging test of choice in adolescents. In MRI scans of the breast, PASH appears as multiple masses that are hypointense in T1 images and hyperintense in T2 images, with irregular or microlobulated borders.⁶ However, the findings of imaging tests are nonspecific, and examination of biopsy samples is necessary to make a definitive diagnosis. The differential diagnosis must include fibroadenoma, based on the clinical and radiological features, and low-grade angiosarcoma (with

[☆] Please cite this article as: Márquez Rivera M, Corredor Andrés B, Azorín Cuadrillero D, Muñoz Calvo MT, Argente J. Hiperplasia estromal pseudoangiomatosa mamaria bilateral. An Pediatr (Barc). 2018;89:309–311.

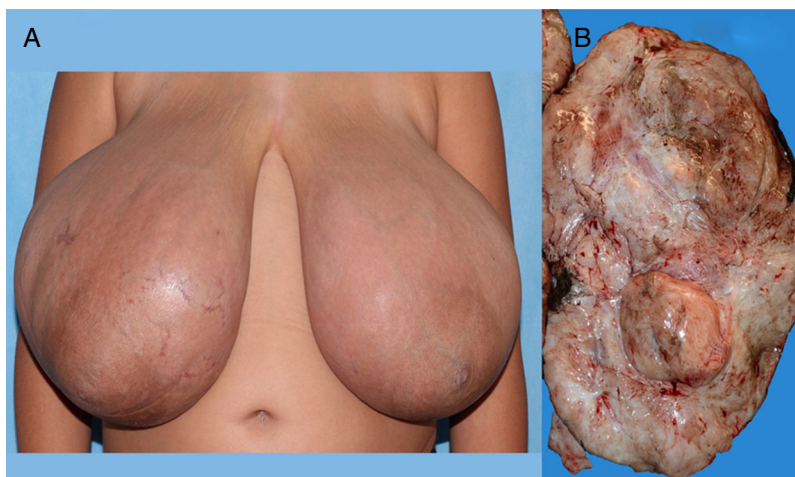

Figure 1 (A) Image of the abnormal breasts. (B) Gross appearance of the surgical specimen.

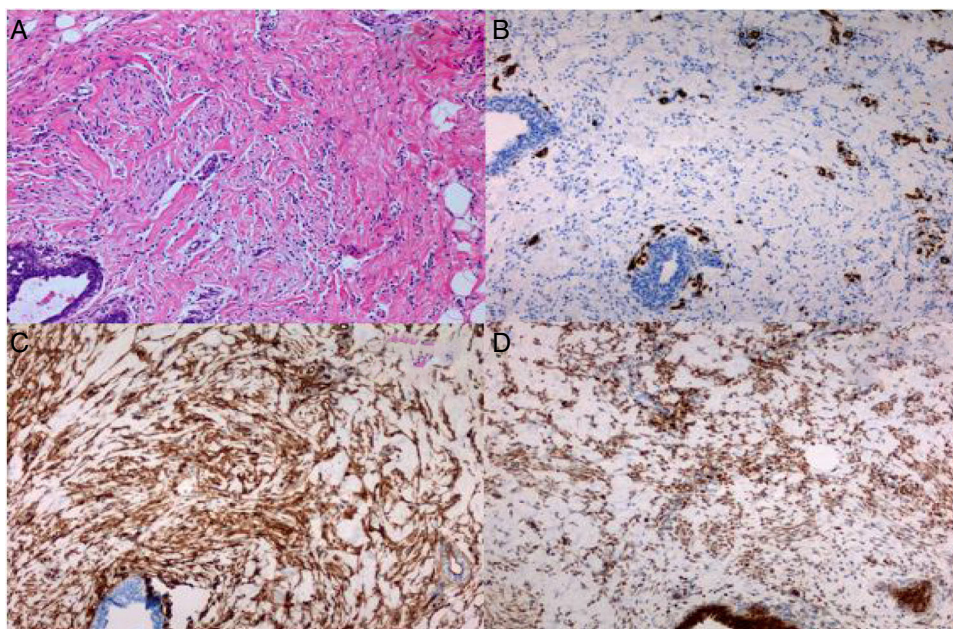

Figure 2 (A) Microscopic images: stroma with interconnected slits lined by spindle cells lacking atypia or mitotic figures. (B, C and D) Immunohistochemical staining.

infiltration and positive for vascular markers such as CD31 and factor VIII) and phyllodes tumour, based on the histological features.¹

Surgery is the first-line treatment if the patient is symptomatic or the lesion is growing rapidly. In localised forms, if the clinical manifestations, radiological features and histology suggest a benign course, a conservative approach with followup of the patient is recommended. Surgery options range from lumpectomy with broad margins (if the lesion is nodular) to mastectomy followed by reconstruction surgery.¹

Massive bilateral PASH is a rare disorder during puberty. Ultrasound examination is the preferred imaging technique for assessment, and the diagnosis is based on histological features. Surgery is the recommended treatment.

References

1. Dai H, Connor C, Cui W, Gatewood J, Fan F. Bilateral diffuse tumorous pseudoangiomatous stromal hyperplasia: a case of bilateral mastectomy in a 29-year-old woman. *Case Rep Pathol.* 2014;2014:250608.
2. Vuitch MF, Rosen PP, Erlandson RA. Pseudoangiomatous stromal hyperplasia. *Hum Pathol.* 1986;17:185–91.
3. Powell CM, Cranor ML, Rosen PP. Pseudoangiomatous stromal hyperplasia (PASH). A mammary stromal tumor with myofibroblastic differentiation. *Am J Surg Pathol.* 1995;19:270–7.
4. Drinka EK, Bargaje A, Erşahin ÇH, Patel P, Salhadar A, Sinacore J, et al. Pseudoangiomatous stromal hyperplasia (PASH) of the breast: a clinicopathological study of 79 cases. *Int J Surg Pathol.* 2012;20:54–8.

5. Talu CK, Boyaci C, Leblebici C, Hacıhasanoglu E, Bozkurt ER. Pseudoangiomatous stromal hyperplasia in core needle biopsies of breast specimens: how often and where we confronted with this lesion? *Int J Surg Pathol.* 2017;25:26–30.
6. Alikhassi A, Ensani F, Omranipour R, Abdollahi A. Bilateral simultaneous pseudoangiomatous stromal hyperplasia of the breasts and axillae: imaging findings with pathological and clinical correlation. *Case Rep Radiol.* 2016;2016:9084820.

María Márquez Rivera^a, Beatriz Corredor Andrés^a, Daniel Azorín Cuadrillero^b, María Teresa Muñoz Calvo^{a,c,d,*}, Jesús Argente^{a,c,d,e}

^a *Servicios de Pediatría y Endocrinología, Hospital Infantil Universitario Niño Jesús, Madrid, Spain*

^b *Servicio de Anatomía Patológica, Hospital Infantil Universitario Niño Jesús, Madrid, Spain*

^c *Departamento de Pediatría, Universidad Autónoma de Madrid, Spain*

^d *CIBER Fisiopatología de la Obesidad y Nutrición, Instituto de Salud Carlos III, Madrid, Spain*

^e *IMDEA Instituto de Alimentación, CEI UAM + CSIC, Madrid, Spain*

* Corresponding author.

E-mail address: maitemunozcalvo@gmail.com

(M.T. Muñoz Calvo).

2341-2879/

© 2017 Asociación Española de Pediatría. Published by Elsevier España, S.L.U. This is an open access article under the CC BY-NC-ND license (<http://creativecommons.org/licenses/by-nc-nd/4.0/>).

Cannabinoid hyperemesis syndrome[☆]



Síndrome de hiperemesis cannabinoide

Dear Editor:

Chronic use of cannabis can cause vomiting, a symptom few users and health care providers are aware of at present.¹

Cannabinoid hyperemesis syndrome (CHS), first described in 2004 by Allen et al. in chronic users of this substance, is characterised by recurrent episodes of nausea, vomiting and abdominal pain that can be alleviated by hot baths, with symptoms resolving fully on cessation of cannabis use, and recurring if cannabis is used again.²

The syndrome manifests in 3 distinct stages: a stage of prodromal illness that may last months or years characterised by episodes of morning sickness and abdominal pain. During this stage, patients may increase their use of cannabis with the aim of alleviating the symptoms. This is followed by the hyperemetic stage, which follows a cyclical pattern of episodes lasting between 24 and 48 h; it is in this period that the compulsive behaviour of taking several long hot showers or baths develops. The third stage is a period of recovery with resolution of symptoms, returning to the habitual bathing frequency if cannabis use has ceased.² The exact cause of CHS remains unknown.

The differential diagnosis of CHS must include conditions such as cyclical vomiting syndromes, abdominal migraine, hyperemesis gravidarum, gastrointestinal, pancreatic or hepatic abnormalities, diseases of the central nervous system, especially intracranial tumours, and endocrine and metabolic disorders, among others.¹

The treatment in the hyperemetic stage consists in supportive measures to address electrolyte disturbances, as commonly used antiemetic drugs are ineffective. There are

recent reports of the use of haloperidol by the oral or the intravenous route and of topical capsaicin with good results.³

The definitive curative treatment of CHS is complete cessation of cannabis use, and a key motivator for the patient is to accept that there is a relationship between cannabis use and the vomiting.⁴

The patient was a female adolescent aged 14 years that visited the emergency department complaining of suffering uncontrollable vomiting episodes every 30 min accompanied by colicky abdominal pain for the past 24 h. She denied any changes in bowel movements or fever. She reported having epigastric abdominal pain in recent months, mainly in the morning, and having lost approximately 4 kg of body weight since the onset of symptoms.

The most relevant finding in the history was that she reported initiating sporadic use of cannabis at age 12 years and using cannabis regularly in the past year. She denied use of any other substances or medication.

The findings of the physical examination were normal. Given the persistence of vomiting unresponsive to common antiemetic drugs, the decision was made to admit the patient to hospital and initiate fluid therapy. Several diagnostic tests were performed: blood tests, pregnancy test, catecholamine urine test, abdominal ultrasound, upper gastrointestinal endoscopy, and abdominal and head computed tomography scans, the results of which were all normal. The urine drug test was positive for cannabis.

On more thorough questioning, she reported that her symptoms started a few hours after sharing 10 cannabis cigarettes with someone else.

Since CHS was suspected, the patient was offered the opportunity of taking a hot shower. This alleviated the symptoms, and the patient stayed several hours in the bathroom.

The patient was discharged with the advice of completely abstaining from cannabis. A few days later she came back to the emergency department with similar symptoms, having started to use cannabis again. Only when she accepted that her symptoms were due to cannabis use did the patient completely abstain from it, from which point the symptoms did not recur.

[☆] Please cite this article as: Torres F, Laveglia V, Molera C, Bonet M. Síndrome de hiperemesis cannabinoide. *An Pediatr (Barc).* 2018;89:311–312.